ERRATUM

Open Access



Erratum to: Novel hyaluronic acid– methotrexate conjugate suppresses joint inflammation in the rat knee: efficacy and safety evaluation in two rat arthritis models

Tatsuya Tamura^{1*}, Yoshinobu Higuchi¹, Hidetomo Kitamura¹, Naoaki Murao¹, Ryoichi Saitoh¹, Tadashi Morikawa² and Haruhiko Sato¹

After publication of this article [1] it was noticed that Figs. 2 and 4 (seen below) contained incorrect characters. The corrected figures can be seen below and the original article has also been updated to reflect this.

Author details

¹Research Division, Chugai Pharmaceutical Co., Ltd., 1-135 Komakado, Gotemba, Shizuoka 412-8513, Japan. ²New Business Planning Department, Denka Co., Ltd., 2-1-1 Nihonbashi-Muromachi, Chuo-ku, Tokyo 103-8338, Japan.

Received: 18 May 2016 Accepted: 19 May 2016 Published online: 31 May 2016

Reference

 Tatsuya T, Yoshinobu H, Hidetomo K, Naoaki M, Ryoichi S, Tadashi M, Haruhiko S. Novel hyaluronic acid-methotrexate conjugate suppresses joint inflammation in the rat knee: efficacy and safety evaluation in two rat arthritis models. Arthritis Res Ther. 2016;18:79. doi:10.1186/s13075-016-0971-8.

Submit your next manuscript to BioMed Central and we will help you at every step:

- We accept pre-submission inquiries
- Our selector tool helps you to find the most relevant journal
- We provide round the clock customer support
- Convenient online submission
- Thorough peer review
- Inclusion in PubMed and all major indexing services
- Maximum visibility for your research

Submit your manuscript at www.biomedcentral.com/submit



BioMed Central

Gotemba, Shizuoka 412-8513, Japan

* Correspondence: tamuratty@chugai-pharm.co.jp

¹Research Division, Chugai Pharmaceutical Co., Ltd., 1-135 Komakado,

Full list of author information is available at the end of the article

© 2016 The Author(s). **Open Access** This article is distributed under the terms of the Creative Commons Attribution 4.0 International License (http://creativecommons.org/licenses/by/4.0/), which permits unrestricted use, distribution, and reproduction in any medium, provided you give appropriate credit to the original author(s) and the source, provide a link to the Creative Commons license, and indicate if changes were made. The Creative Commons Public Domain Dedication waiver (http://creativecommons.org/publicdomain/zero/1.0/) applies to the data made available in this article, unless otherwise stated.

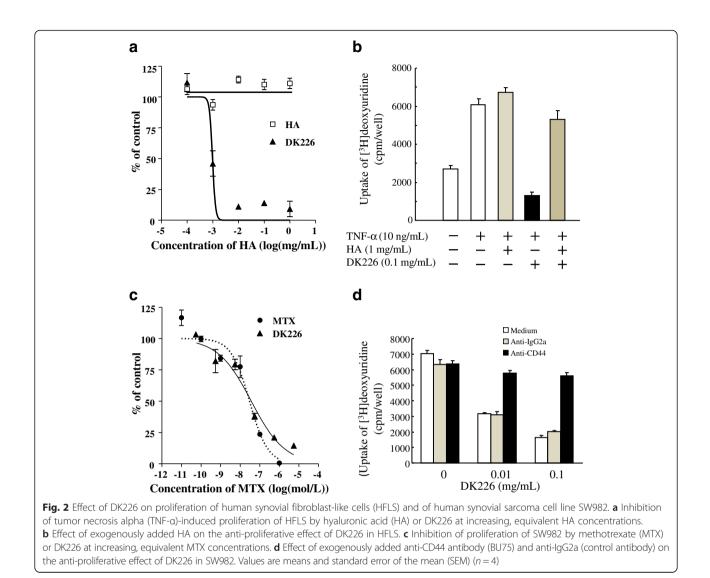

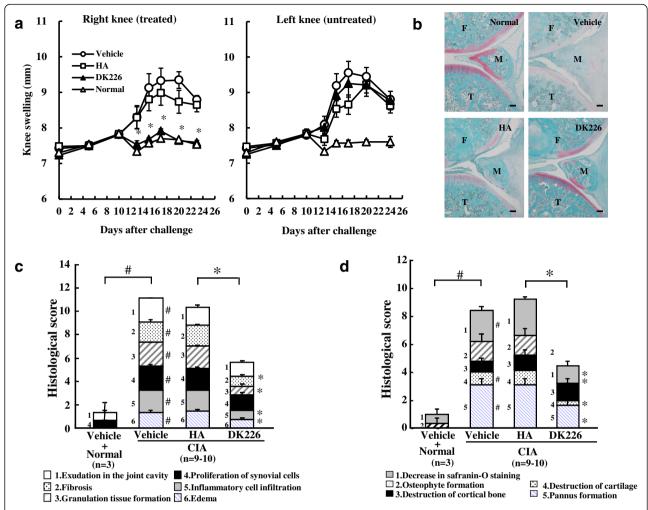

Fig. 4 Effect of DK226 on collagen-induced arthritis (CIA) in rat knee joints. **a** Effect of intra-articular hyaluronic acid (HA) (0.5 mg) or DK226 (0.5 mg HA-equiv, 26 nmol MTX-equiv) on knee swelling of the right knee (treated) shown on the *left panel*, and the effect in the left knee (untreated) shown on the *right panel*. **b** Histopathology of the right knee joints after treatment with intra-articular HA or DK226. Sections were stained with safranin O/fast green. *T* tibia, *M*meniscus, *F* femur. Scale bars indicate 100 μ m. **c** and **d** Histologic analysis of synovial tissue (**c**) and lateral condyle of the femur (**d**). Values are means and standard error of the mean (SEM) (n = 3-10 in **a**, **c** and **d**: n = 3, Normal + vehicle; n = 9-10, CIA + vehicle, HA or DKA226). [#] P < 0.05: significantly different from Normal + vehicle group (Wilcoxon rank sum test). *P < 0.05: significantly different from HA group (Wilcoxon rank sum test)